

Figure 1. Hepatic explant specimen from patient 2.



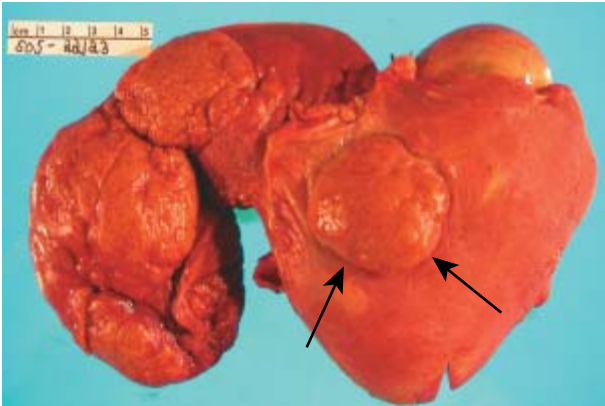

The liver is only about one third of the normal size (480 g) and consists predominantly of diffuse collapse. Islands of surviving intact lobular parenchyma consist of regenerative nodules (*arrows*).