



## Temporal Arteritis



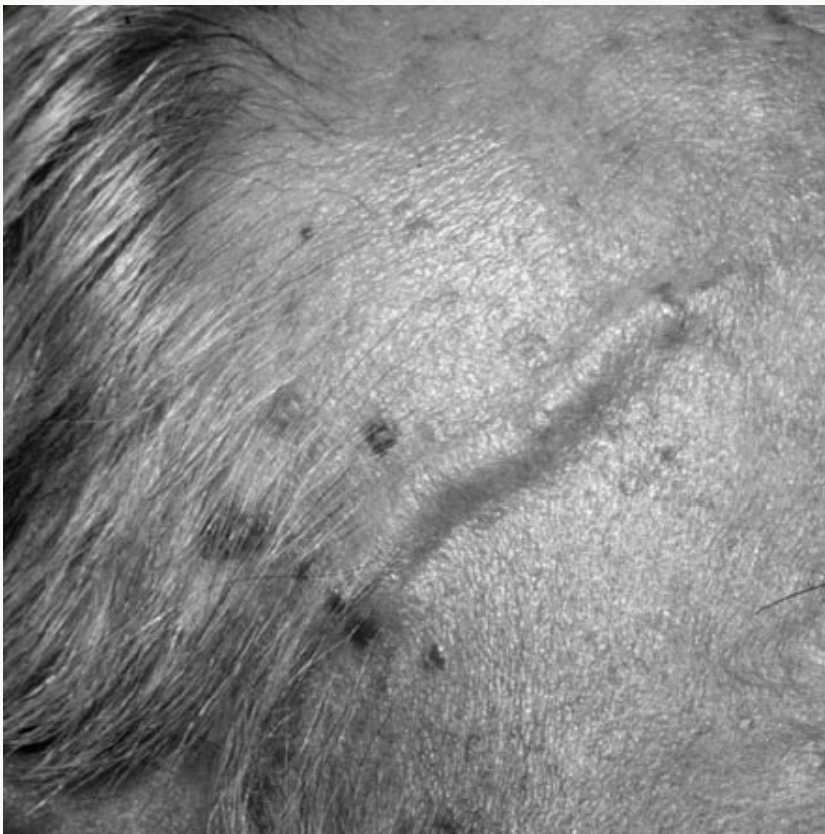

This image shows impressive swelling of the temporal artery in a patient with temporal arteritis. This degree of swelling is unusual.