



Livedo Reticularis



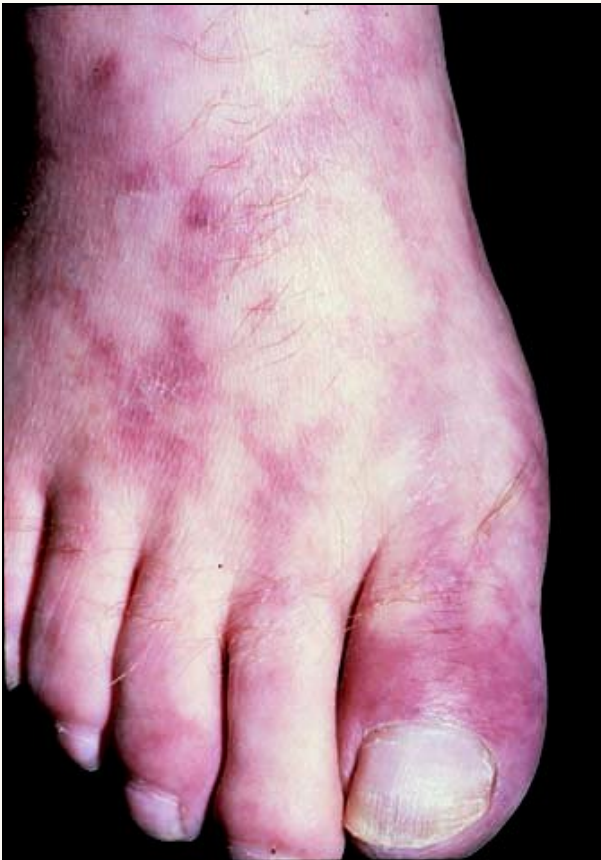

Irregular reticular (netlike) erythema that can result from vasculitis. The erythema blanches with pressure.