



## Septic Hip Arthritis



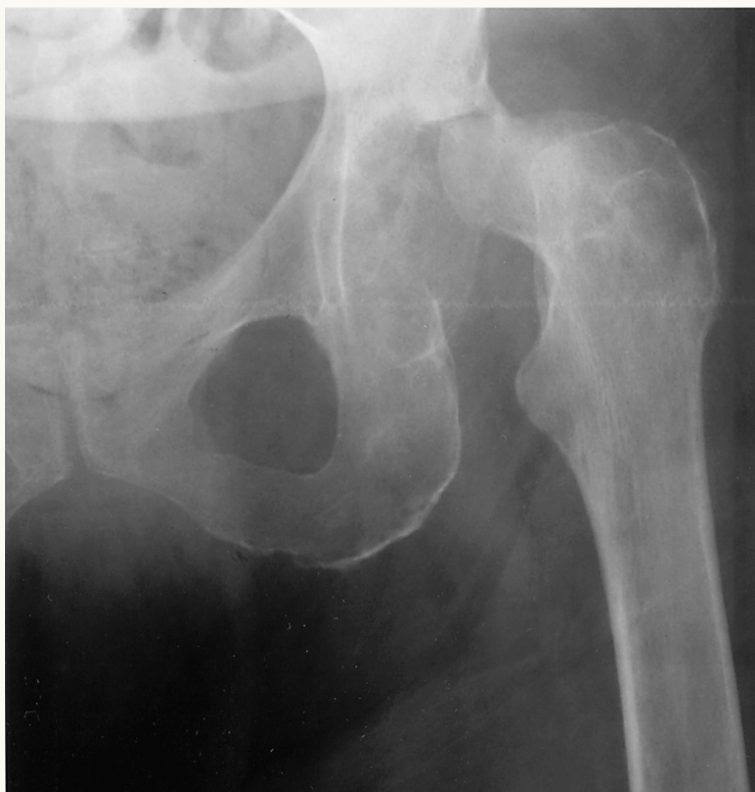

Radiograph of an infected hip in a patient with underlying rheumatoid arthritis. The x-ray shows extensive destruction of the cortical bone on both the acetabular and femoral sides of the hip joint.