



## Rheumatoid Arthritis



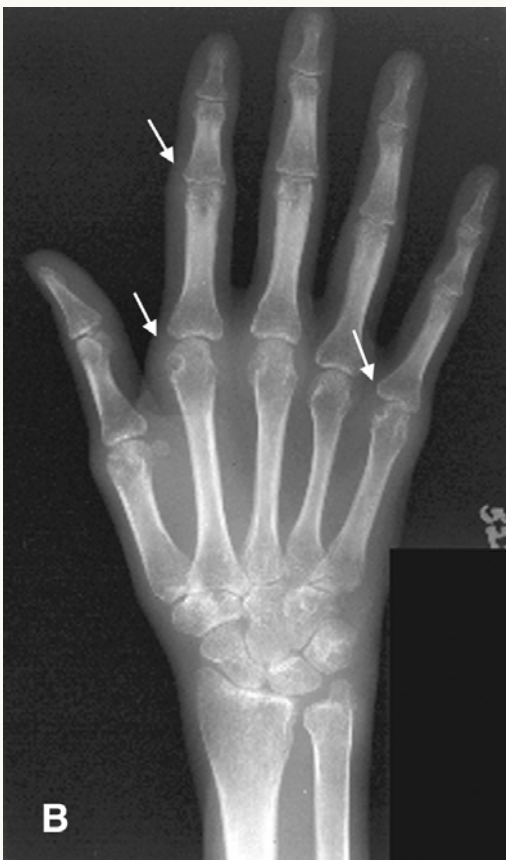

This x-ray shows some of the key features of rheumatoid arthritis including soft tissue swelling, juxta-articular osteoporosis, margin erosion of subchondral bone (arrows), and joint space narrowing.