



Rheumatoid Nodule



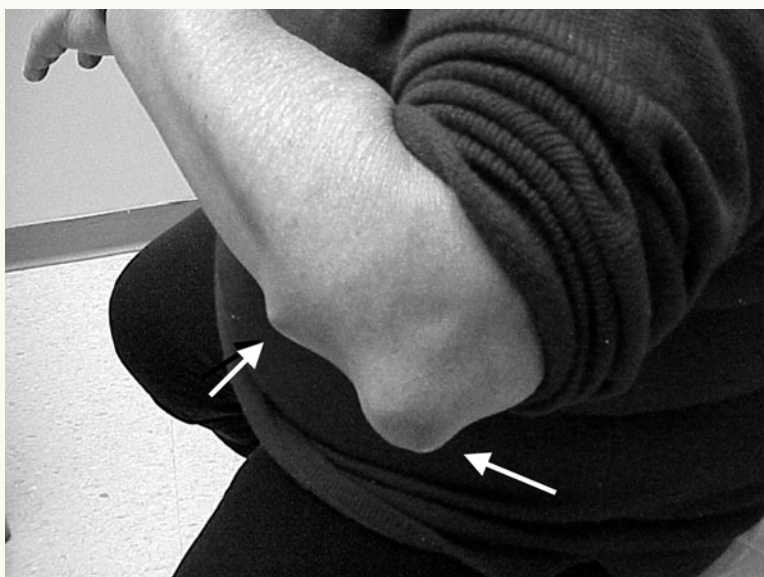

Fixed or movable nodules on the extensor surfaces of the elbow may be seen in gout or rheumatoid arthritis. The nodules may be smooth or irregular in shape. It may be impossible to distinguish between the two, but findings on the physical for evidence of either gout or rheumatoid arthritis can help differentiate. This patient had other finding compatible with rheumatoid arthritis.