



Erythematous rash



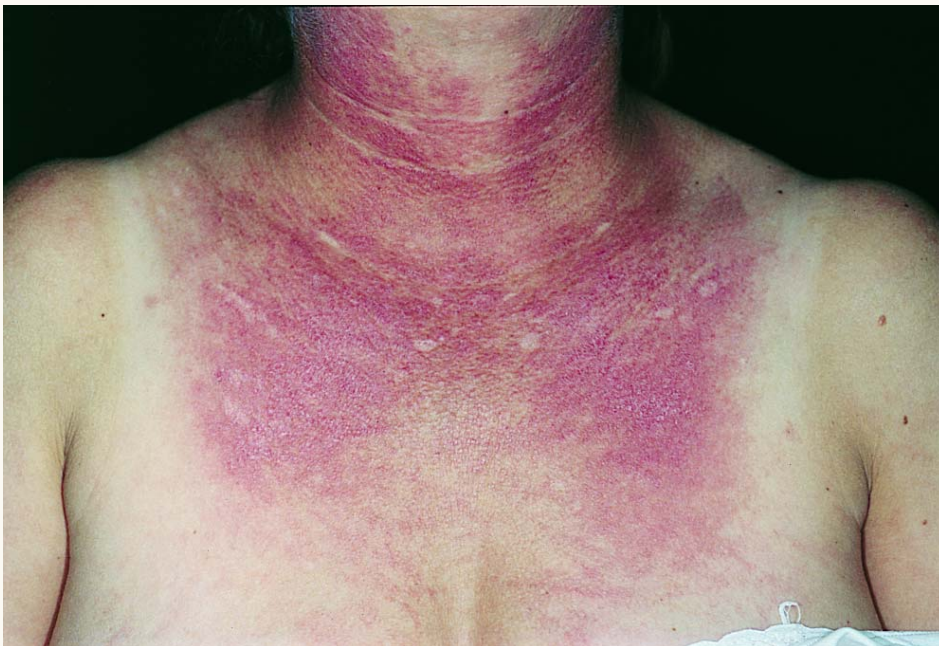

Macular erythema also may be associated with dermatomyositis. This condition develops in the shape of a shawl across the nape of the neck, upper back, and posterior shoulders and in a V-shaped pattern along the neck and upper chest as in this patient.