



Dermatomyositis



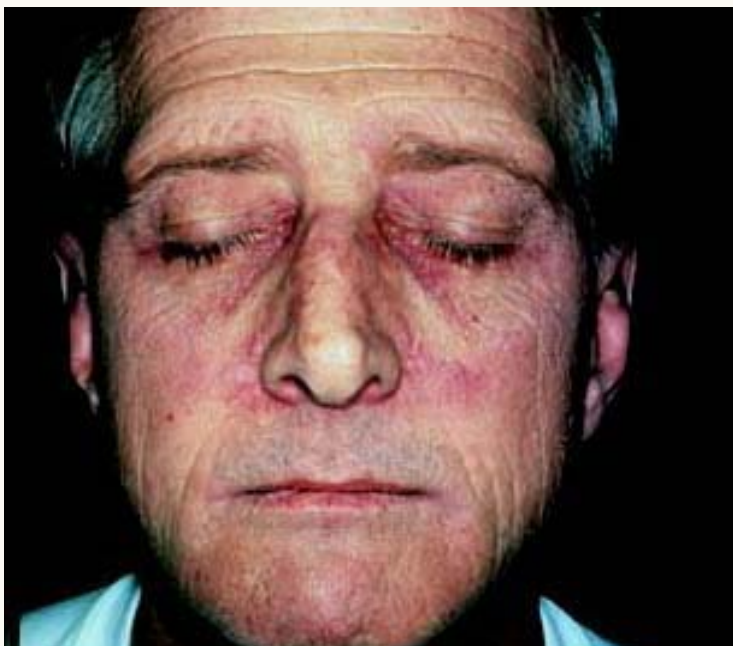

This patient has erythema that extends to the upper eyelids with the characteristic purplish discoloration (heliotrope). Scalp erythema is also a frequent finding.