



Hand Osteoarthritis



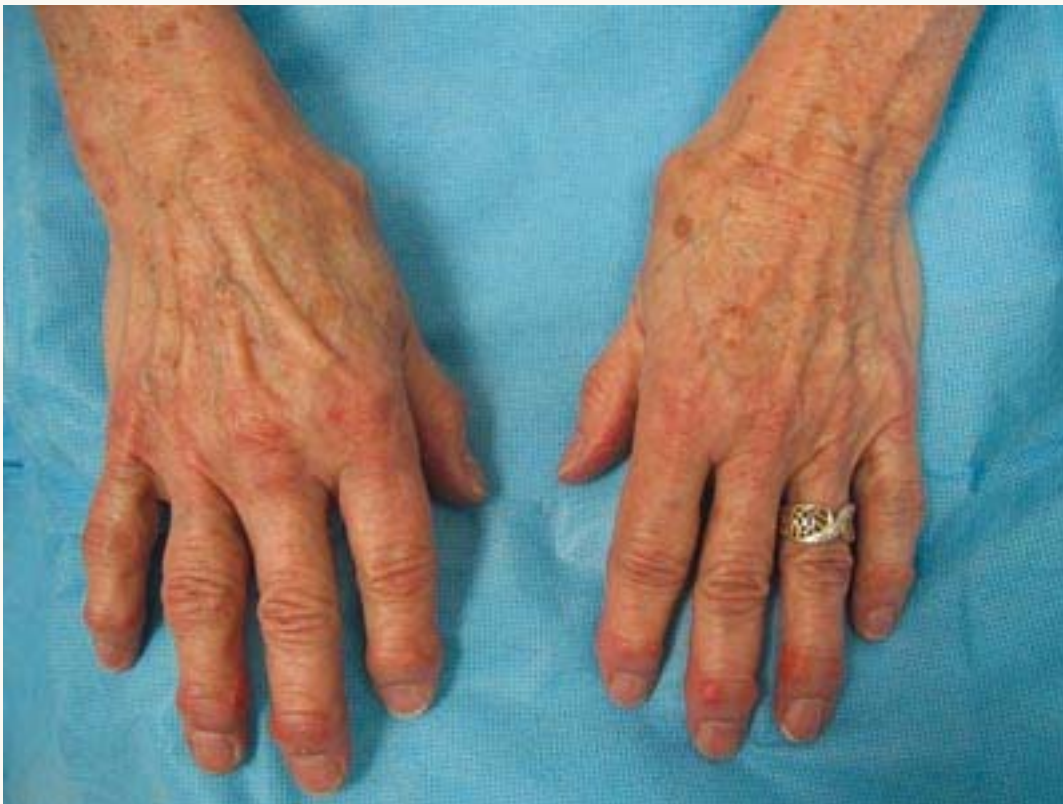

In this patient with osteoarthritis of the hands, note the involvement of the DIP and PIP joints and sparing of the MCP joints. Notice that involvement of the first CMC joint at the base of the thumb results in “squaring” of base of the hand.