



Knee Effusion



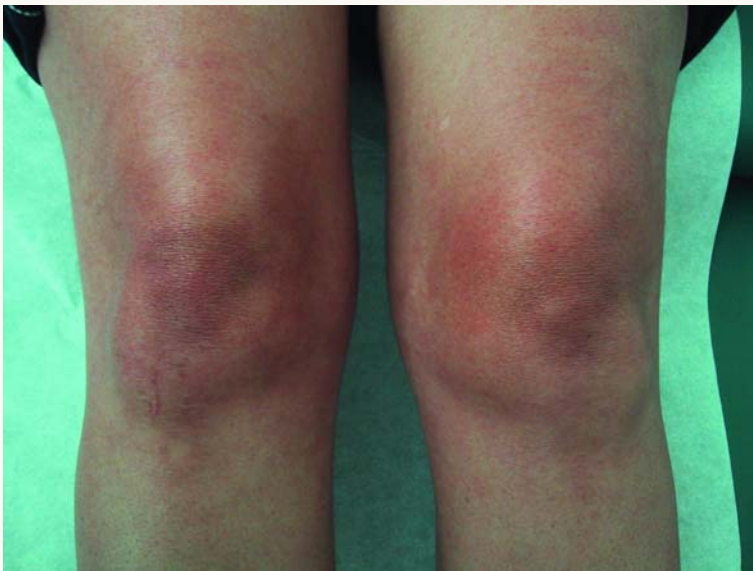

This patient with inflammatory arthritis has notable effusions of the knees. Fluid bulges are just distal to the patella, particularly on the left knee.