



Interstitial Lung Disease



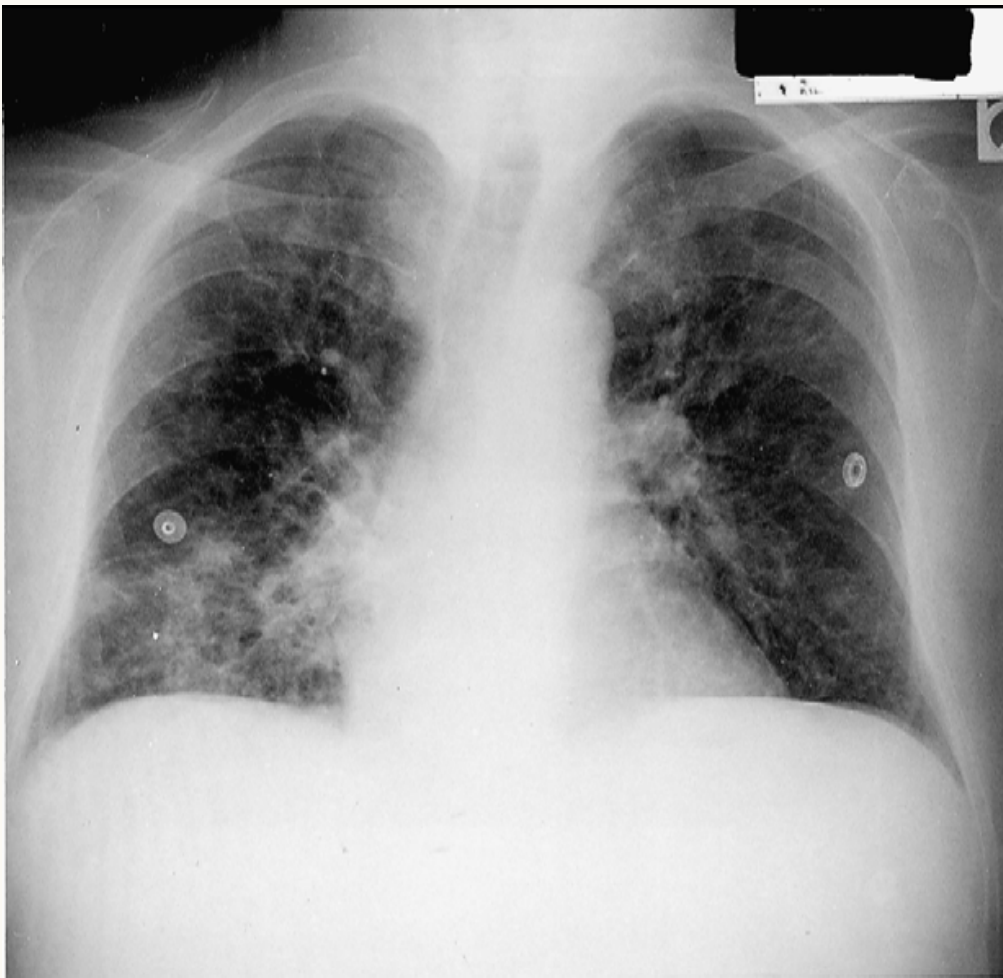

This radiograph shows increased interstitial markings throughout the pulmonary parenchyma, especially marked in the right base which has a "honeycomb" appearance characteristic of interstitial lung disease.