



CT Scan



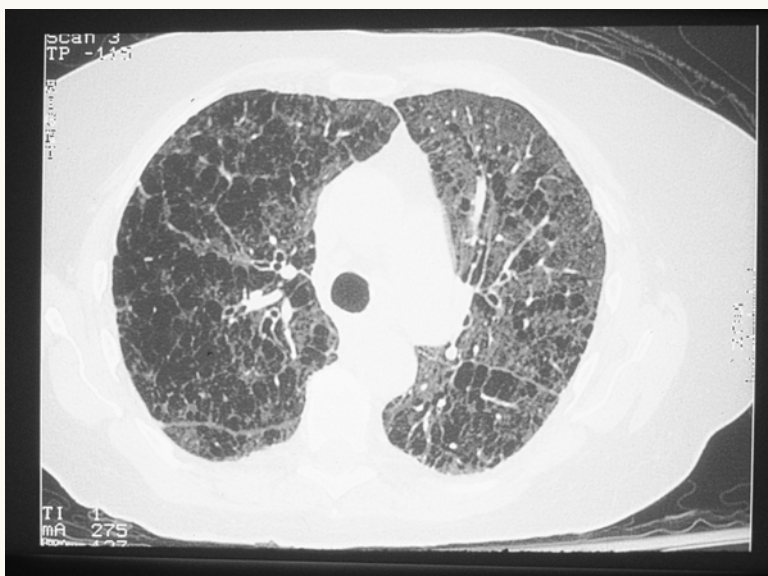

This CT scan shows large cystic air spaces consistent with the diagnosis of moderate to severe chronic obstructive pulmonary disease.