



Left Pneumothorax



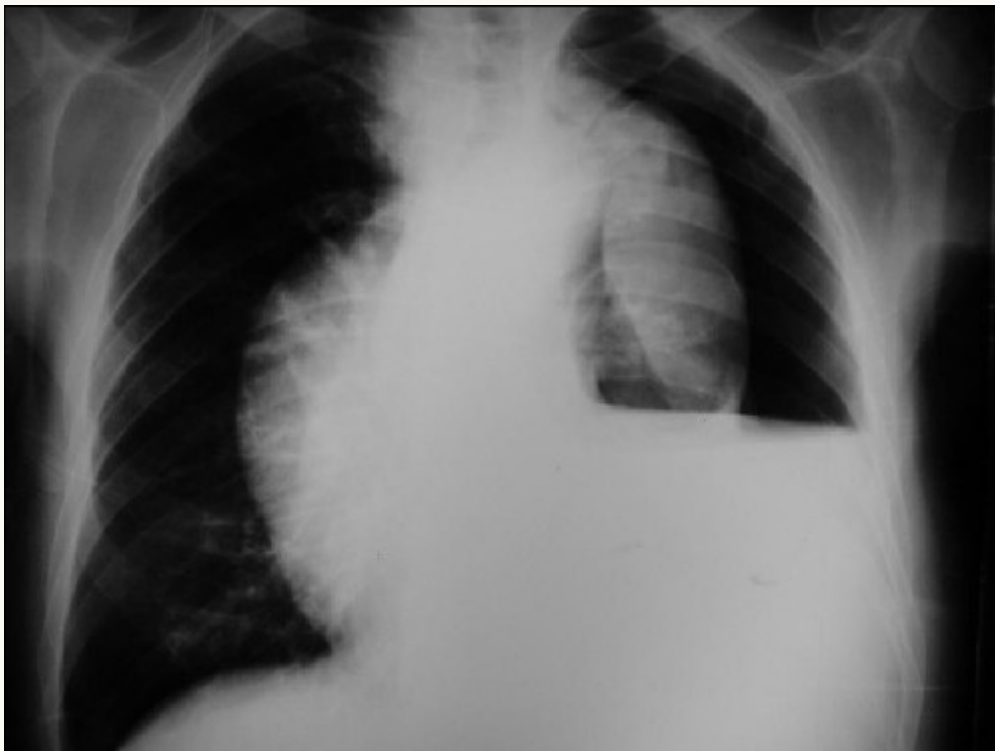

This x-ray shows an iatrogenic pneumothorax following therapeutic thoracentesis for massive malignant effusion.

From Physicians' Information and Education Resource (PIER), *Thoracentesis* module.