



Emphysema



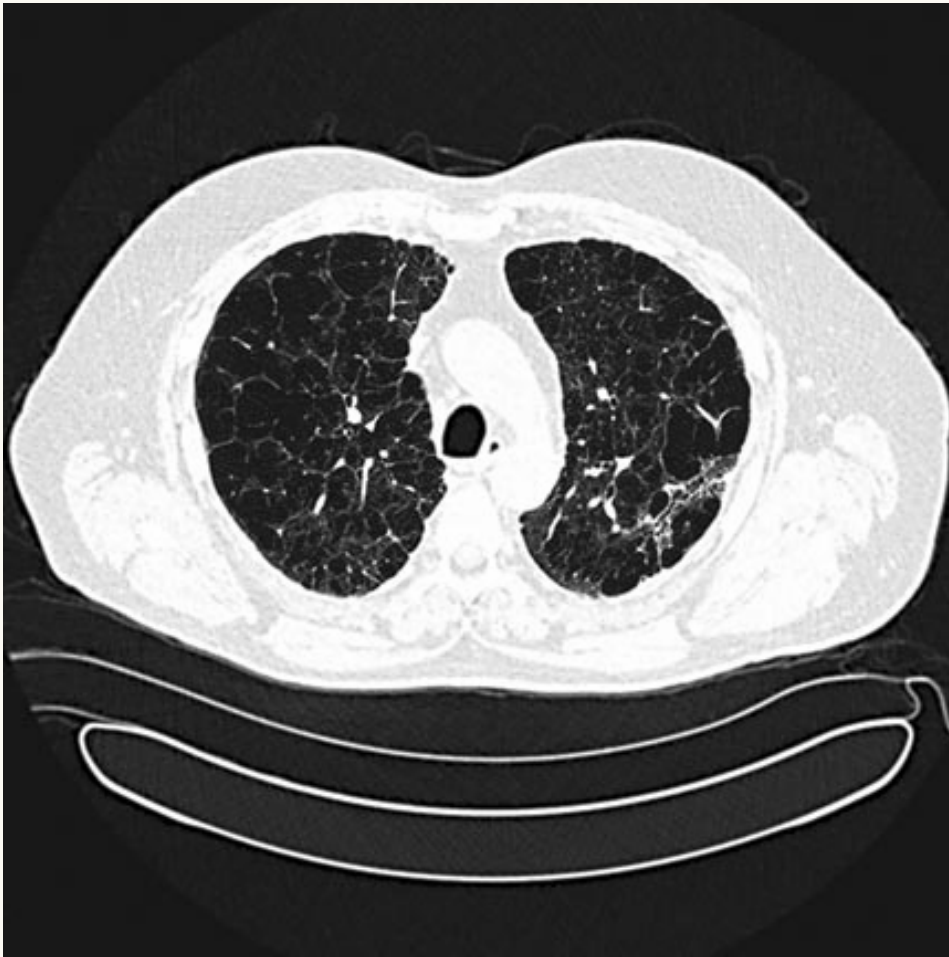

High resolution CT scan showing changes compatible with centrilobular emphysema. Note the large air spaces and absence of vascular markings.