



## Nummular eczema



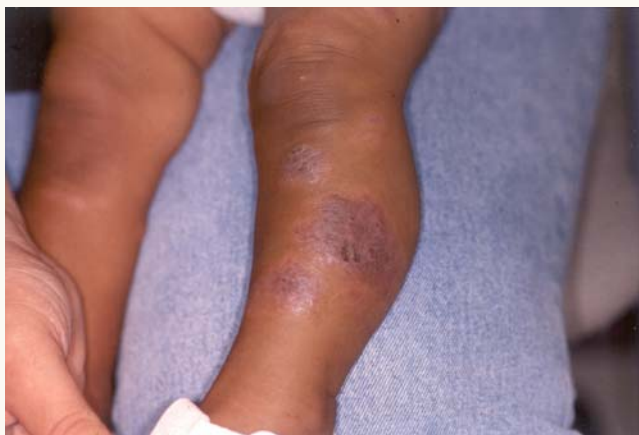

Nummular eczema is a common benign cutaneous eruption presenting as sharply demarcated, red, itchy patches with evidence of papules, scaling, slight crusting, and some serous oozing. This slide shows nummular eczema on the legs of a child.