



Psoriasis



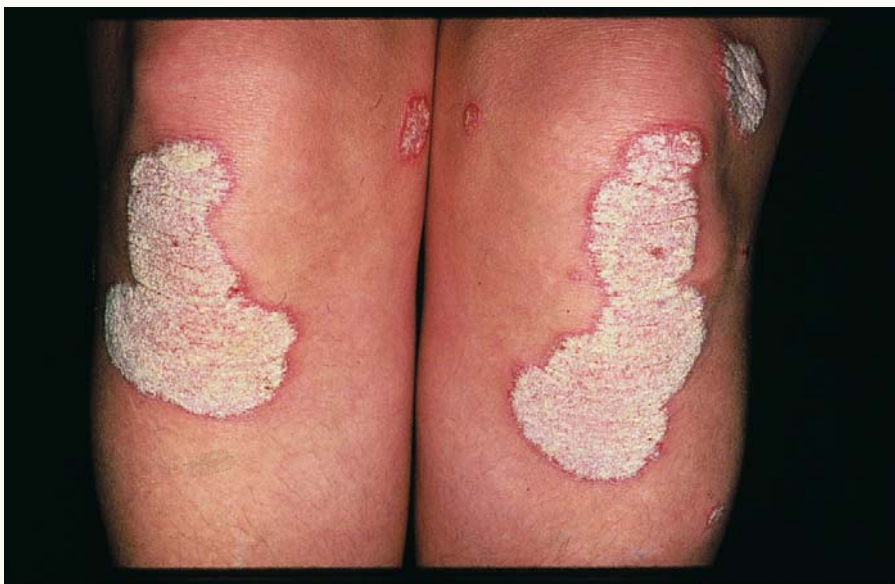

Psoriasis is a common, non-malignant papulosquamous disorder. The plaque variety presents as an erythematous plaque or patch with a dense silvery scale that is associated with pinpoint bleeding when it is removed.