



Paget's Disease



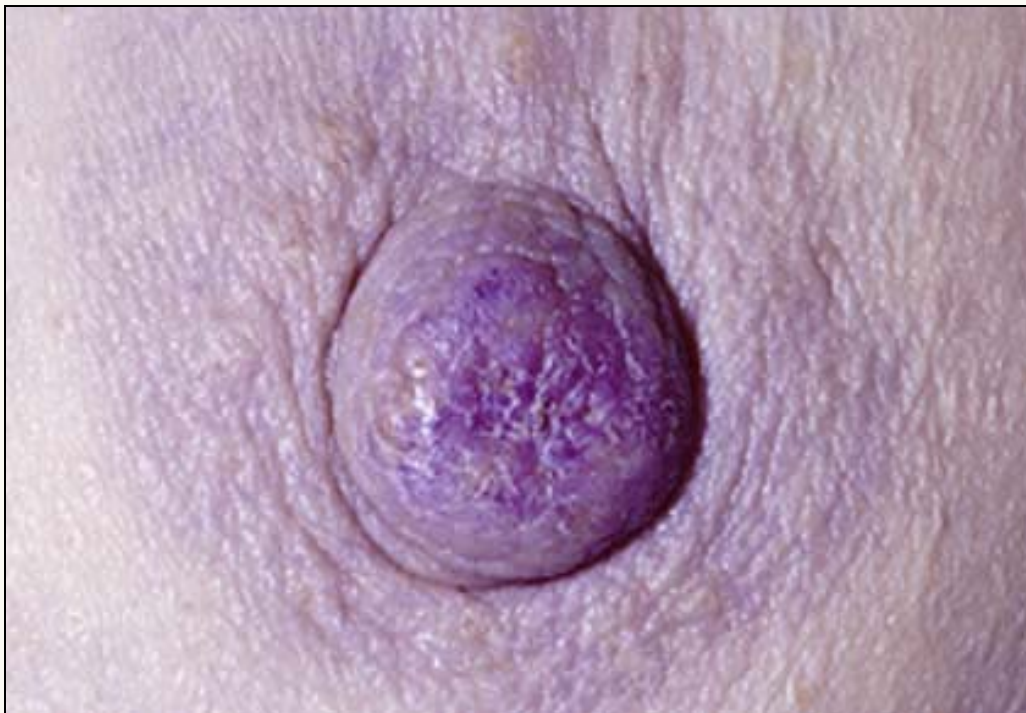

Paget's disease of the breast (intraepithelial adenocarcinoma) presents as an eczematous eruption of the nipple.