



## Subarachnoid Hemorrhage



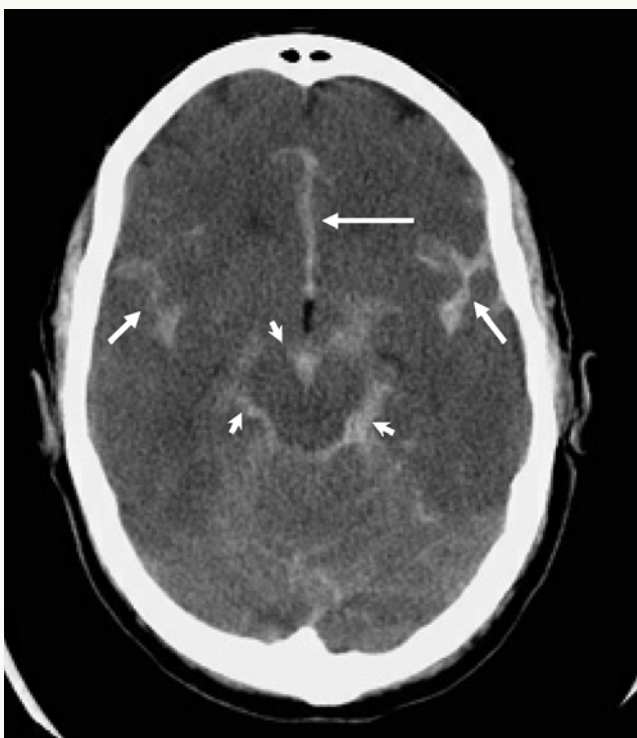

This image shows hyperdensity (blood) in the Sylvian fissures (short arrows), the interhemispheric fissure (long arrow), and the cisterns surrounding the brainstem (arrowheads).