



Digit Osteomyelitis



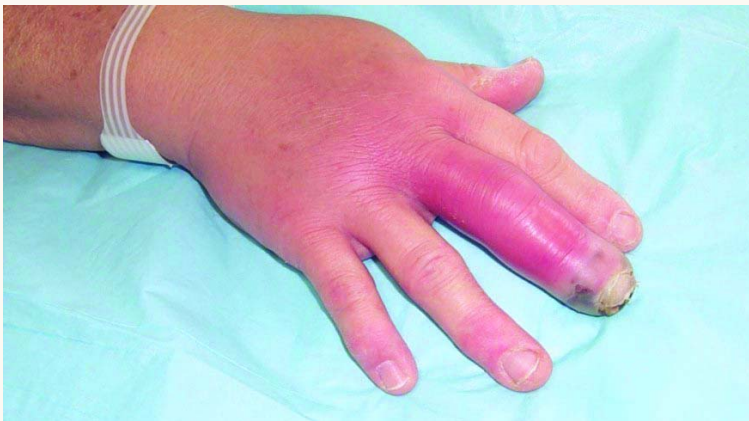

This digit with obvious signs of cellulitis also had an underlying osteomyelitis.