



## CT of Vertebral Osteomyelitis



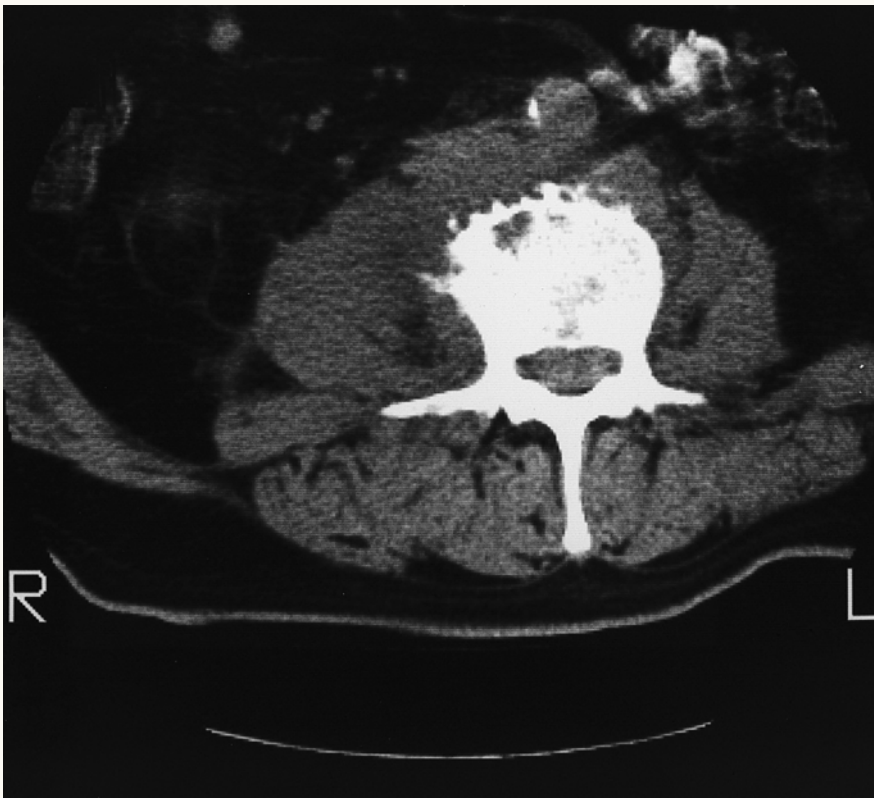

Computed tomography of tissue around vertebrae showing erosion of the vertebral body and asymmetric enlargement of the right psoas muscle due to vertebral osteomyelitis.