



MRI of Vertebral Osteomyelitis



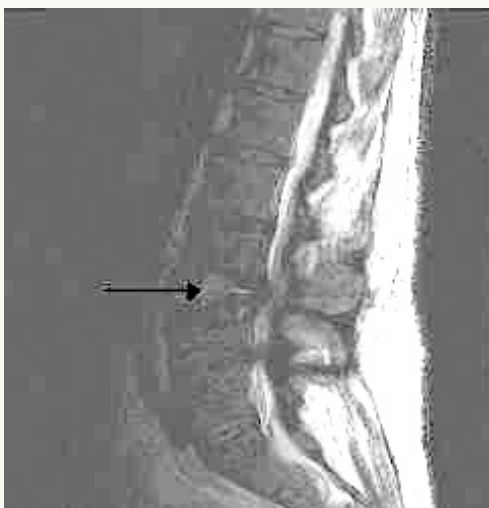

MRI of the spine shows moderate destruction of the inferior L3 and superior L4 vertebral bodies compatible with diskitis/osteomyelitis. There is moderate to marked narrowing of the thecal sac at this level due to retropulsion of an enhancing bony fragment.