

## Reactivation Tuberculosis



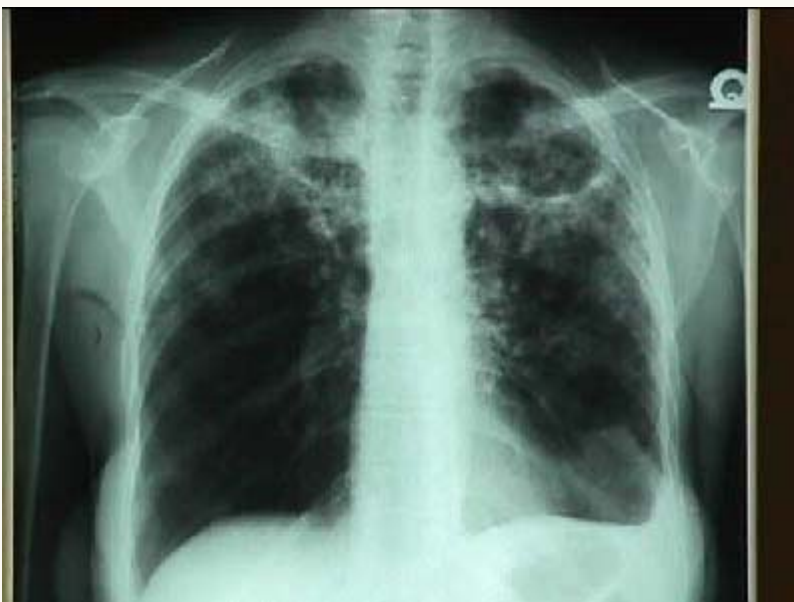

Chest x-ray showing bilateral upper lobe infiltrates and cavitation characteristic of reactivation tuberculosis.