



Kaposi's Sarcoma



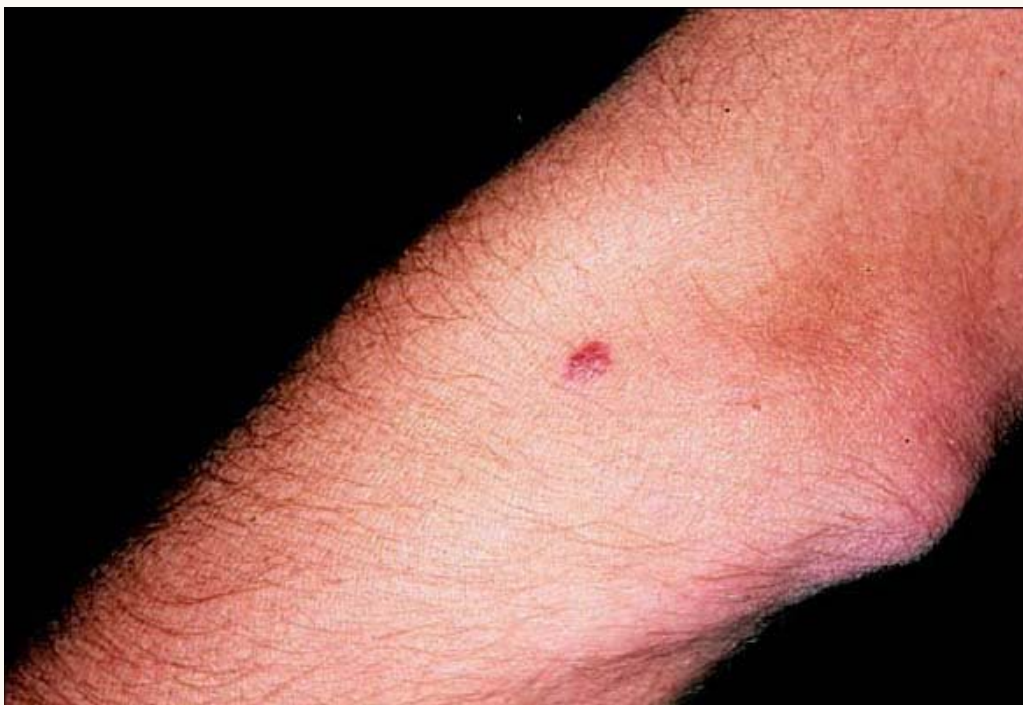

Vascular-appearing nonblanching papule characteristic of Kaposi's sarcoma. Kaposi's sarcoma is a low-grade vascular tumor associated with infection with human herpesvirus 8 (HHV-8).