



## Cytomegalovirus Retinitis



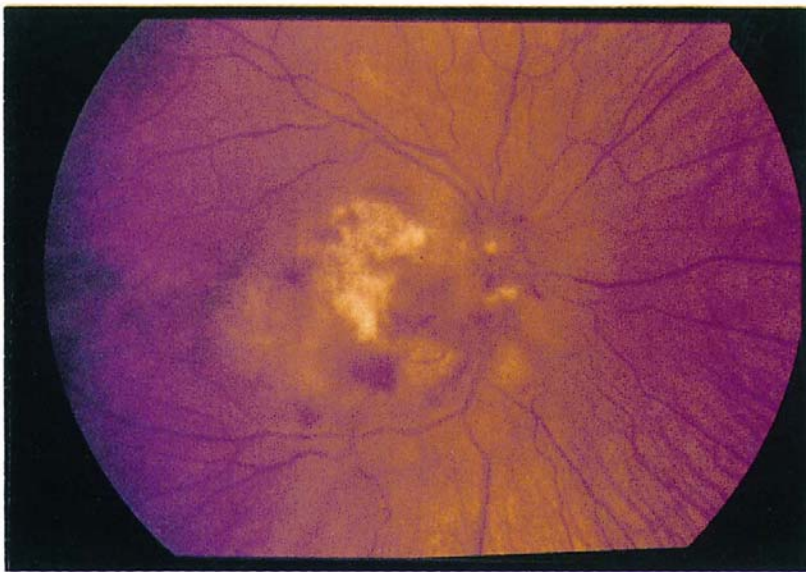

Characteristic retinal infiltrates and hemorrhages of cytomegalovirus retinitis involving the macula and optic nerve.