



HIV Fat Redistribution



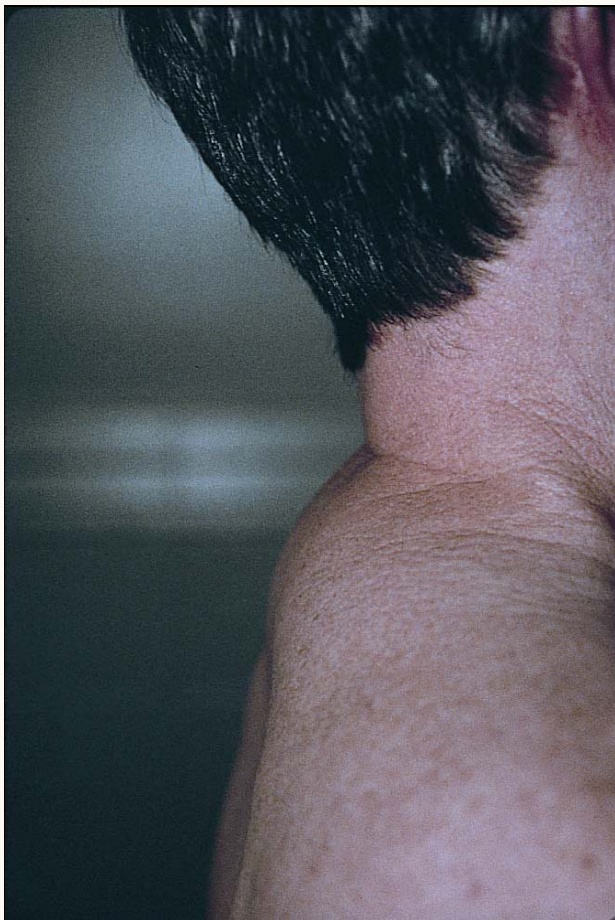

HIV infected patient who has developed fat redistribution on upper back ("buffalo hump") secondary to highly active antiretroviral therapy.