



Condylomata Lata



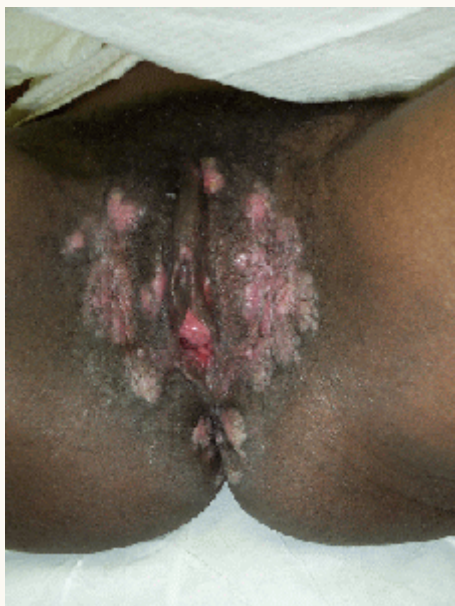

Multiple condylomata lata lesions in the perineum of a young woman with secondary syphilis. The lesions are extremely contagious.

Courtesy of Lenore Asbel, MD, Drexel University College of Medicine and the Philadelphia Department of Public Health.