



## Primary Syphilis



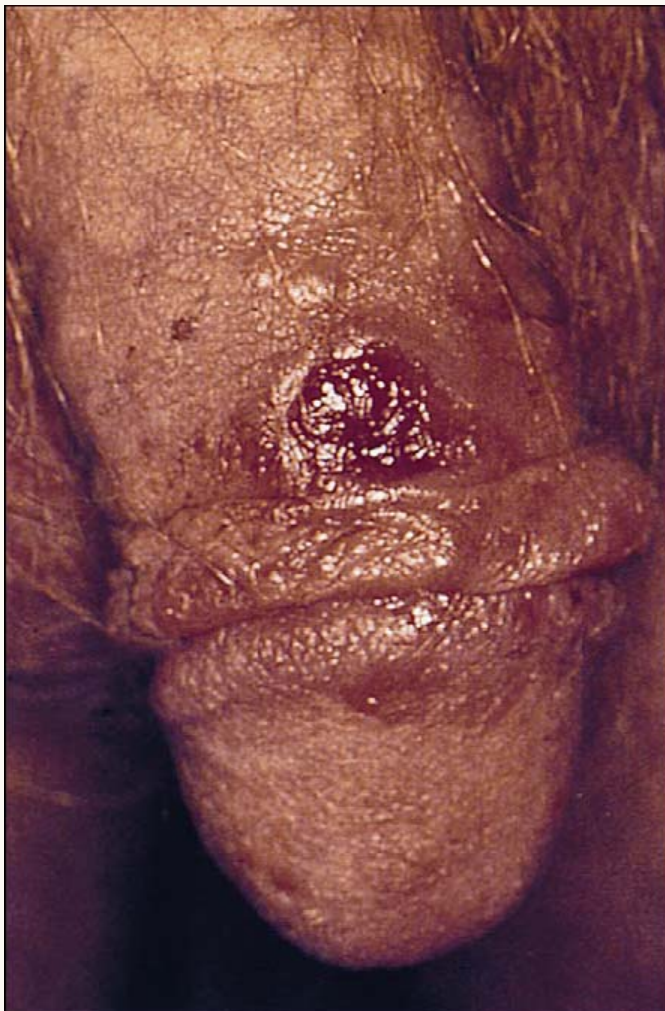

This nonpainful, clean-based ulcer on the glans penis is characteristic of a chancre associated with primary syphilis.