



## Meningococemia



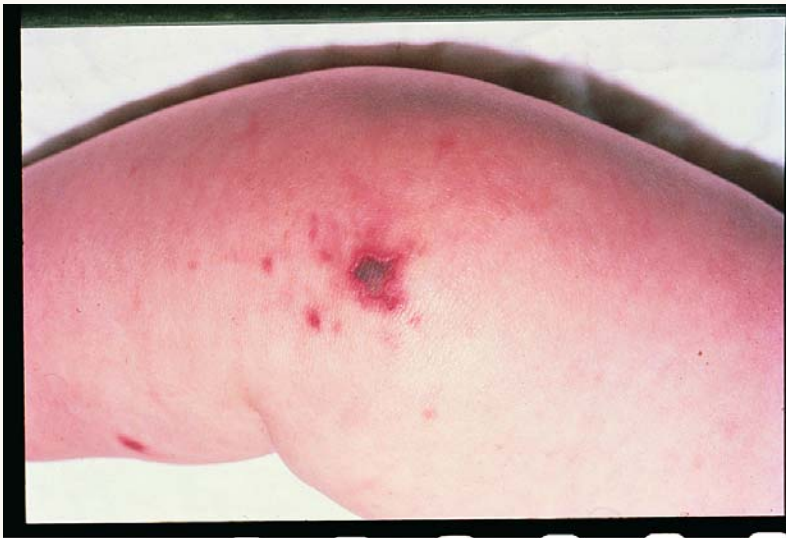

This classic skin lesion of meningococemia are stellate, gray-black necrotic lesions as seen in this patient with septic shock.