



## Lytic Bone Lesions



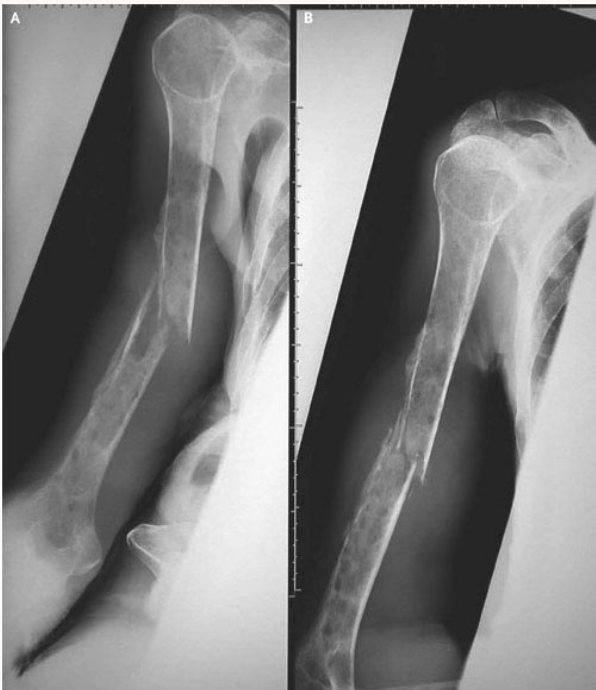

Multiple lytic bone lesions and a pathological fracture in a patient with multiple myeloma.