



## Auer Rod



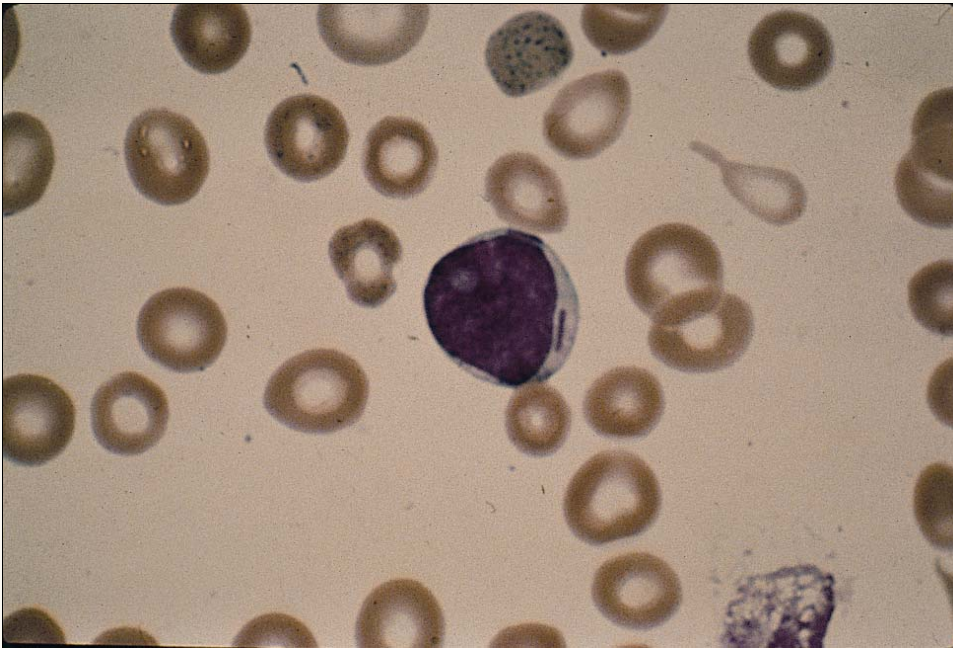

An immature cell with a large nucleus, dispersed chromatin, and a prominent nucleoli. The cytoplasm contains azurophilic granules and a rod-shaped inclusion characteristic of an Auer rod establishing the diagnosis of acute myeloid leukemia.