



Anal Fistula



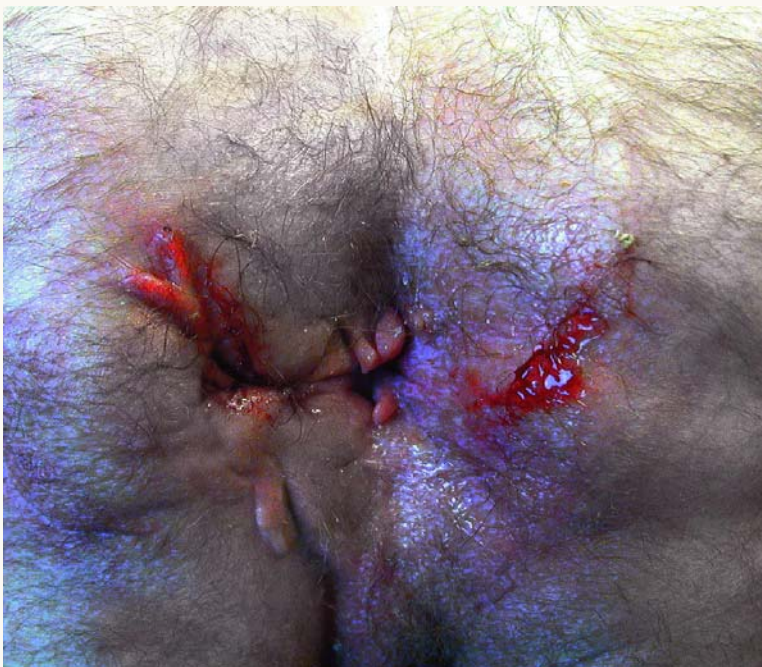

This picture shows a perianal fistula in a patient with Crohn's disease. The surrounding skin is erythematous and indurated. Hypertrophic skin tags in the anal canal are common in Crohn's disease and may be confused with external hemorrhoids.