



## Palmar Erythema



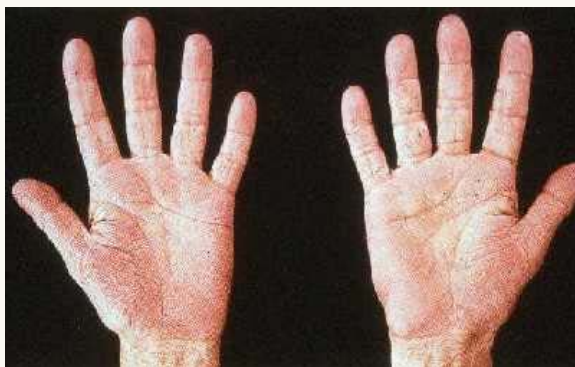

Palmar erythema is caused by abnormal sex hormone metabolism. The enhanced redness is found on the thenar and hypothenar eminences and spares the central palm. Palmar erythema is not specific for cirrhosis.