



Dupuytren's Contracture



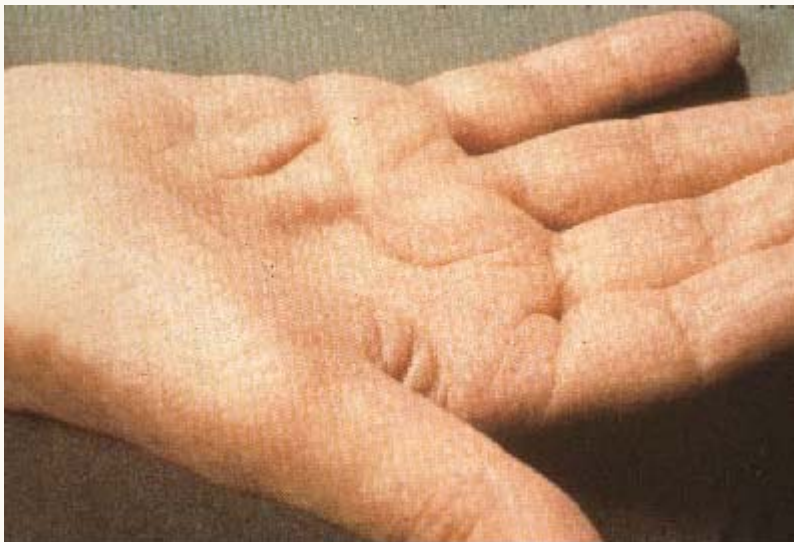

Characteristic nodular fibrosing lesions over the palmar tendons with bands radiating distally are features of Dupuytren's contractures. They are not specific for alcohol abuse.