



## Ascites



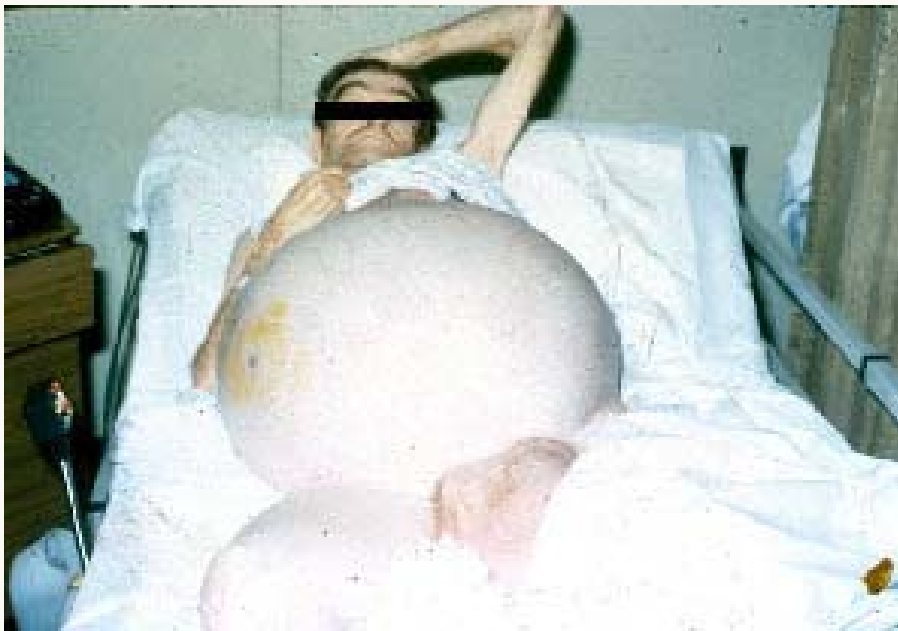

Massively distended abdomen with bulging flanks characteristic of ascites. Note the povidone stain on the abdomen, site of a recent diagnostic paracentesis for spontaneous bacterial peritonitis.