



## Porphyria cutanea tarda



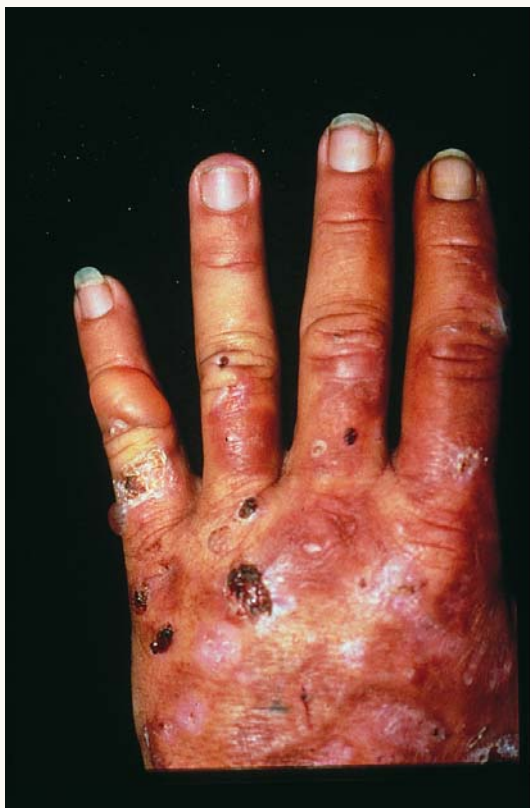

Vesicles, bullae, and erosions in a patient with porphyria cutanea tarda related to underlying hepatitis C virus infection.