



## Radiation Proctitis



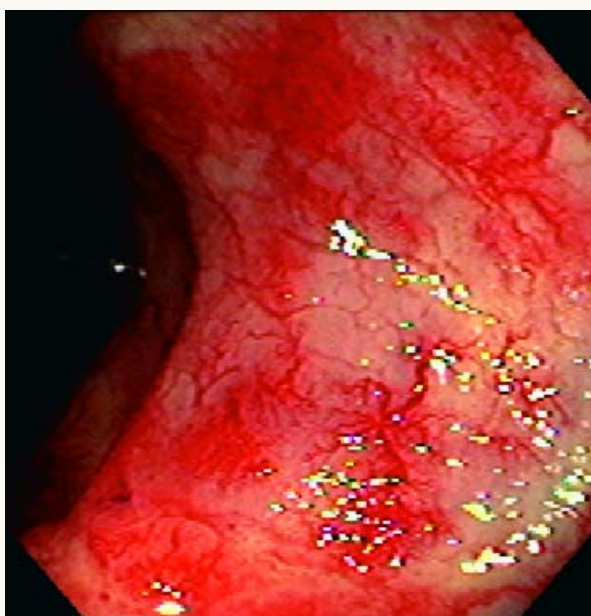

Endoscopic view of radiation proctitis, a complication of prior radiation therapy for pelvic (e.g., prostate, cervix) malignancy. Mucosal damage appears pale and friable with telangiectasias, which can be multiple and large, and can be a source of gastrointestinal bleeding.