



Necrotizing Pancreatitis



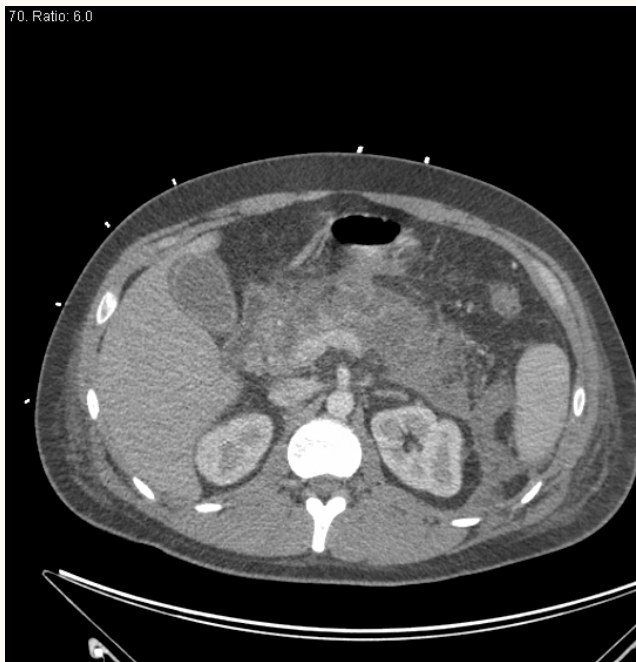

Contrast enhanced CT scan of the pancreas showing marked hypoperfusion in a patient with necrotizing pancreatitis. Pancreatic necrosis is indicated by contrast unenhanced areas.