



Interstitial Pancreatitis



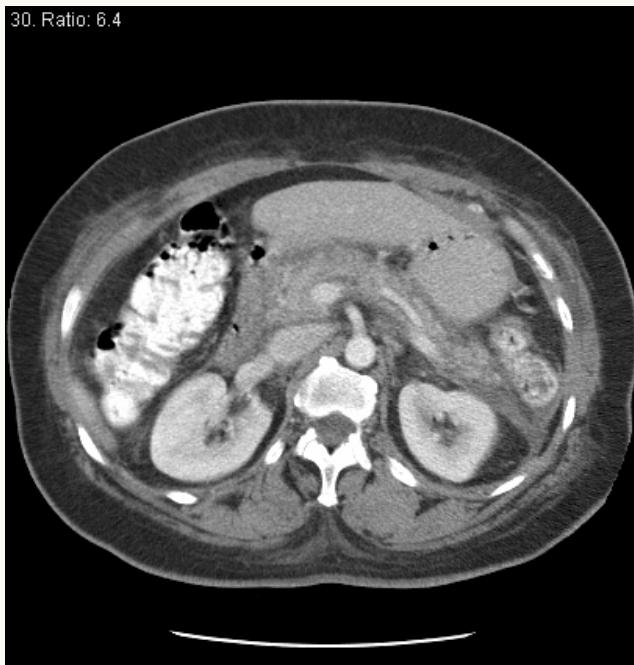

In this contrast enhanced CT scan of the pancreas, there is diffuse enlargement of the gland, including contour irregularities and inhomogeneous attenuation compatible with interstitial pancreatitis.