



Normal Gallbladder



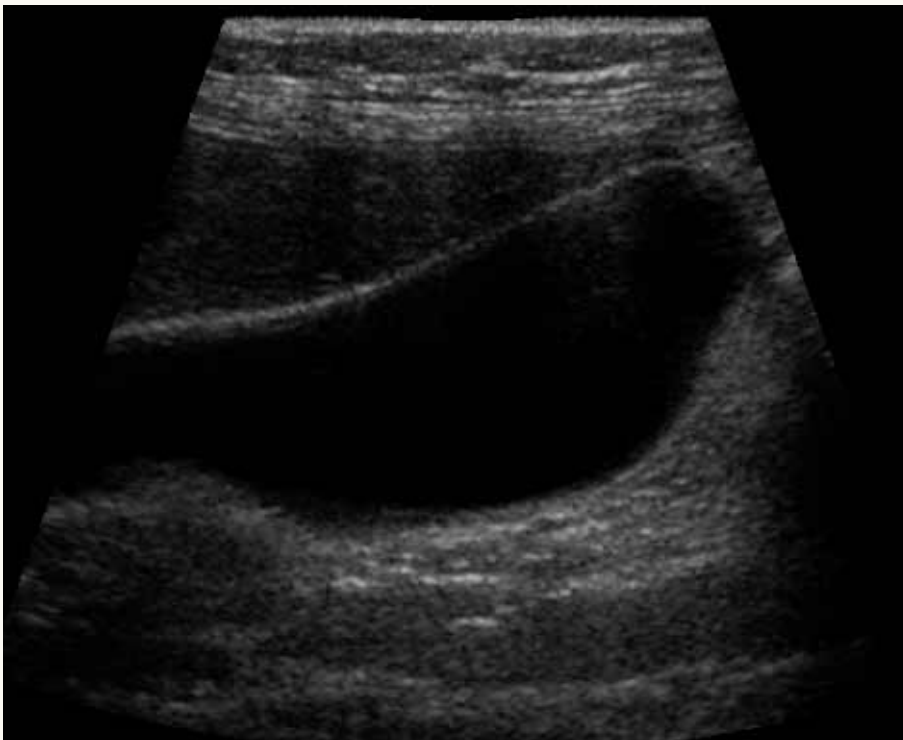

An ultrasound of a normal gallbladder. The gallbladder wall is denoted by a thin white line. The gallbladder is filled with fluid and appears black.

Reprinted with permission, SonoSite, Inc.