



Pneumobilia



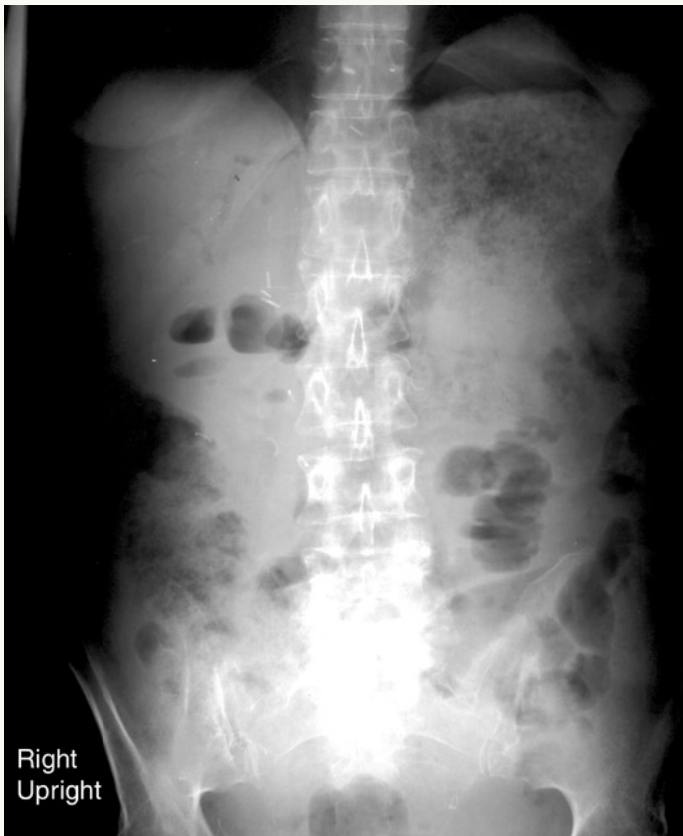

Plain film of the abdomen showing air in the hepatic biliary tree and dilated loops of bowel. Air in the biliary tree and signs of bowel obstruction support the diagnosis of fistula between the biliary tree and bowel, most likely created by a gallstone that obstructed the cystic duct, eroded through the wall, and is now obstructing the small bowel.