



## Pheochromocytoma



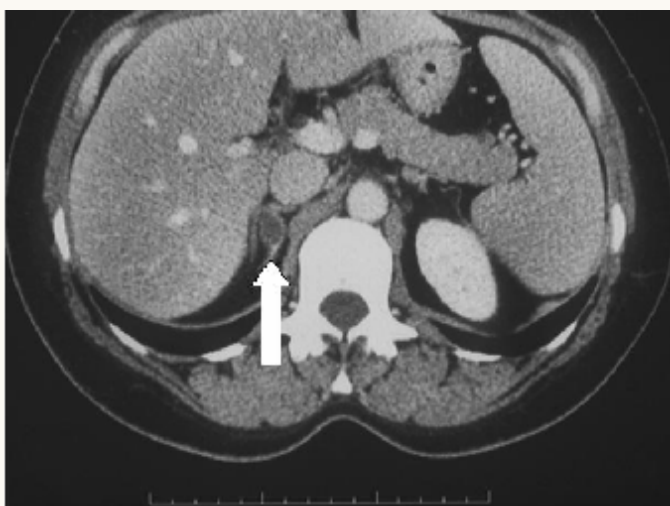

A 5-cm heterogenous, contrast enhancing, left adrenal pheochromocytoma (arrow) on contrast enhanced adrenal CT scan.