



Grave's Ophthalmopathy



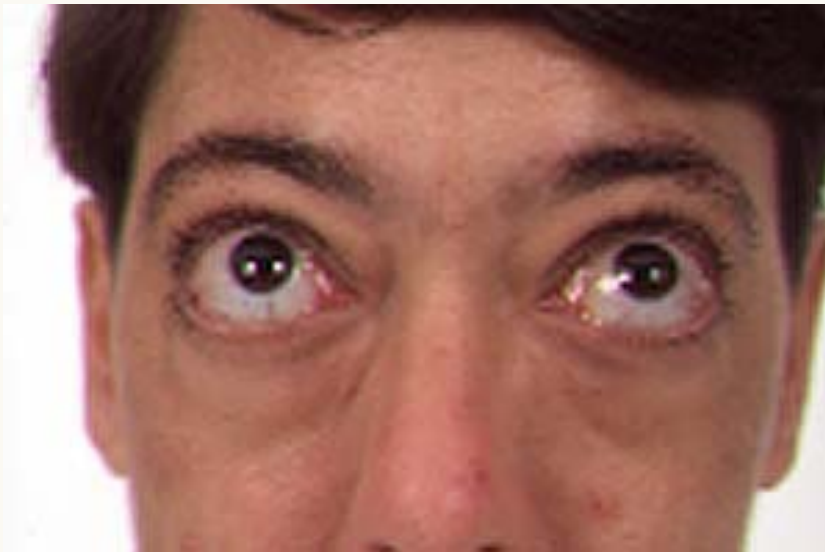

Soft tissue swelling and inflammation as well as severe bilateral proptosis are seen in this patient, characteristic of Grave's ophthalmopathy.